

Comprehensive Review of Clinical Presentation, Multimodality Imaging, and Therapeutic Strategies for Inflammatory Breast Cancer

Description

Prompt and accurate diagnosis of inflammatory breast cancer (IBC) remains a clinical and radiological challenge due to overlapping features with benign inflammatory conditions such as mastitis. Because of the poor prognosis of this rare, locally advanced breast cancer, timely diagnosis by biopsy and imaging escalation is critical. IBC has a unique imaging presentation compared with noninflammatory breast cancer. Optimizing imaging test utilization is essential for early and accurate diagnosis of primary breast lesions as well as distant metastases, evaluating treatment response, and possibly minimizing unnecessary diagnostic testing.

Learning Objectives

Upon completing this activity, the reader should/should be able to

1. Recognize the clinical and imaging features of IBC.
2. Determine the optimal combination of imaging modalities for IBC evaluation and treatment response evaluation by understanding the strengths and limitations of each modality.
3. Have current knowledge of the standard-of-care multimodal treatment approach for IBC.

Target Audience

- Radiologists
- Related imaging professionals

Authors

Huong T. Le-Petross, MD, FRCPC, FSBI; Sadia Salem, MD; Megha Kapoor, MD; Susie Sun, MD; MD Anderson Inflammatory Breast Cancer Team; Wendy A. Woodward, MD, PhD

Affiliations: Department of Breast Imaging, University of Texas MD Anderson Cancer Center, Houston, Texas (Le-Petross, Kapoor, MD Anderson Inflammatory Breast Cancer Team). Department of Breast Medical Oncology, University of Texas MD Anderson Cancer Center, Houston, Texas (Salem). Department of Breast Surgical Oncology, University of Texas MD Anderson Cancer Center, Houston, Texas (Sun). Department of Breast Radiation Oncology, University of Texas MD Anderson Cancer Center, Houston, Texas (Woodward).

Commercial Support

None

Accreditation/Designation Statement

This activity has been planned and implemented in accordance

with the accreditation requirements and policies of the Accreditation Council for Continuing Medical Education (ACCME) through the joint providership of the Institute for Advanced Medical Education (IAME) and Anderson Publishing. IAME is accredited by the ACCME to provide continuing medical education for physicians. IAME designates this activity for a maximum of 1.5 *AMA PRA Category 1 Credit™*. Physicians should claim only the credit commensurate with the extent of their participation in the activity.

Instructions

1. Review this article in its entirety.
2. Visit appliedradiology.org/SAM2.
3. Login or create an account.
4. Complete the post test and review the discussion and references.
5. Complete the evaluation.
6. Print your certificate.

Estimated Time for Completion

1.5 hours

Date of Release and Review

June 26, 2025

Expiration Date

June 27, 2026

Disclosures

Planner: Erin Simon Schwartz, MD, discloses no relevant financial relationships with any ineligible companies.

Authors: The authors disclose no relevant financial relationships with any ineligible companies.

IAME has assessed conflicts of interest with its faculty, authors, editors, and any individuals who were in a position to control the content of this CME activity. Any relevant financial relationships were mitigated with an independent peer review of this activity, and no conflicts or commercial bias

were detected. IAME's planners, content reviewers, and editorial staff disclose no relationships with ineligible entities.

Comprehensive Review of Clinical Presentation, Multimodality Imaging, and Therapeutic Strategies for Inflammatory Breast Cancer

Huong T. Le-Petross, MD, FRCPC, FSBI; Sadia Salem, MD; Megha Kapoor, MD; Susie Sun, MD; MD Anderson Inflammatory Breast Cancer Team; Wendy A. Woodward, MD, PhD

Keywords: Inflammatory Breast Cancer, Rare Breast Cancer, Mammogram, Ultrasound, MRI, PET/CT, Breast Cancer Treatment, Skin Thickening

Introduction

Inflammatory breast cancer (IBC) is a rare, locally advanced invasive cancer that commonly presents with skin redness (erythema) and swelling (edema). Diagnosing IBC is difficult, and prompt identification is crucial when a patient presents with a reddened or inflamed breast. According to the National Cancer Institute's Surveillance, Epidemiology, and End Results data, the

incidence of IBC was 2.76 cases per 100,000 from 1973 to 2015.¹ IBC has a higher mortality rate compared with noninflammatory advanced breast cancers,^{1,2} with an overall relative 5-year survival rate of approximately 40.5%, which is even lower among Black patients.¹

Specific clinical criteria for diagnosing IBC include rapid onset of erythema, edema, and/or peau d'orange with a duration of less than 6 months; inflammation occupying

more than one-third of the breast; and pathological confirmation of invasive carcinoma.³ The rapid onset distinguishes IBC from noninflammatory, locally advanced cancer.⁴ In addition to clinical diagnosis, multimodality imaging tests improve IBC detection and confirmation, with the aim of improving overall survival. Breast MRI has been found to be most beneficial for identifying primary lesions and evaluating treatment response, while ¹⁸F-FDG PET/CT plays a significant role in detecting distant metastases at initial diagnosis for appropriate treatment selection. Here, we offer an overview of current approaches to diagnosis and treatment of IBC.

Affiliations: Department of Breast Imaging, University of Texas MD Anderson Cancer Center, Houston, Texas (Le-Petross, Kapoor, MD Anderson Inflammatory Breast Cancer Team). Department of Breast Medical Oncology, University of Texas MD Anderson Cancer Center, Houston, Texas (Salem). Department of Breast Surgical Oncology, University of Texas MD Anderson Cancer Center, Houston, Texas (Sun). Department of Breast Radiation Oncology, University of Texas MD Anderson Cancer Center, Houston, Texas (Woodward).

Disclosures: The authors have no conflicts of interest to disclose. None of the authors received outside funding for the production of this original manuscript and no part of this article has been previously published elsewhere.

Clinical Diagnosis

The clinical presentation of IBC arises from the diffuse and rapid obstruction of lymphatics in the breast by tumor emboli, leading to edema and hyperemia of the blood vessels in the skin.⁵ The most commonly used definition of IBC is based on the American Joint Committee on Cancer (AJCC) Staging System, 8th edition. This system defines IBC, stage T4d, as a clinicopathological entity characterized by diffuse erythema and edema involving approximately a third or more of the skin of the breast.⁶ The system requires a pathological diagnosis of invasive cancer in less than 6 months from initial symptom presentation⁶; however, while pathological identification

of dermal lymphatic emboli is pathognomonic, it is not required for diagnosis. In addition, although skin erythema is a mandatory criterion for diagnosis under the staging system, it may not be present or may fluctuate or diminish over time.

The difficulty of diagnosing IBC was highlighted in an extensive external review of medical photographs and records of 270 patients with IBC across 6 sites in Egypt, Tunisia, and Morocco.⁷ The clinical diagnosis was based on an expert panel consensus statement. Among the cases, 76% met the consensus criteria, but only 36% adhered to the AJCC 8th edition.^{6,8} Nevertheless, 86% of the cases were confirmed as IBC through photographic review adherence to the consensus statement by independent, external experts.⁷ An

expert panel convened by the Susan G. Komen Foundation recently validated a more formal and quantitative definition of IBC that incorporates clinical, pathological, and imaging features that may improve diagnosis.⁹

The incidence of IBC among women with breast cancer is low, typically estimated at 2-3%.^{1,10} However, according to the available references, IBC's incidence among women presenting with breast inflammation ranges from 5-50%.¹¹⁻¹³ Dabi et al proposed a diagnostic algorithm emphasizing the importance of identifying and treating IBC as an oncologic emergency. According to this algorithm, all nonlactating patients with inflammatory symptoms should undergo imaging. If malignancy is suspected but no focal mass abnormality is amenable to biopsy, a skin punch biopsy of the most involved skin should be obtained. A negative biopsy indicates the need for MRI with biopsy.¹¹ In lactating patients with strongly suspected acute mastitis, beginning with a "test and treat" strategy is a reasonable approach. If no improvement is observed within 2 weeks of antibiotic therapy, further imaging studies should be obtained.¹¹ At one tertiary surgical referral center, IBC accounted for 50% of cases presenting with inflammatory symptoms.¹² Thus, a high index of suspicion is warranted. Patients with presumed benign mastitis that does not resolve quickly with medical therapy should undergo imaging and image-guided biopsy.

Radiological Diagnosis of IBC

Mammography

Patients with suspected IBC are often initially referred for mammography despite the modality's limitation in detecting lesions in dense breast parenchyma. In many

Figure 1. Bilateral mediolateral oblique digital mammogram at the diagnosis of the inflammatory breast cancer case demonstrates diffuse left breast enlargement, trabecular thickening (solid arrows), and global skin thickening up to 9 mm (dashed yellow arrows). BI-RADS Category 5: highly suggestive of malignancy. Left axillary adenopathy is partially visible on mammogram (green arrow). Breast biopsy at the 12 o'clock position reveals triple-negative invasive ductal carcinoma and ductal carcinoma in situ. Biopsy of the left axillary node was positive for malignancy.

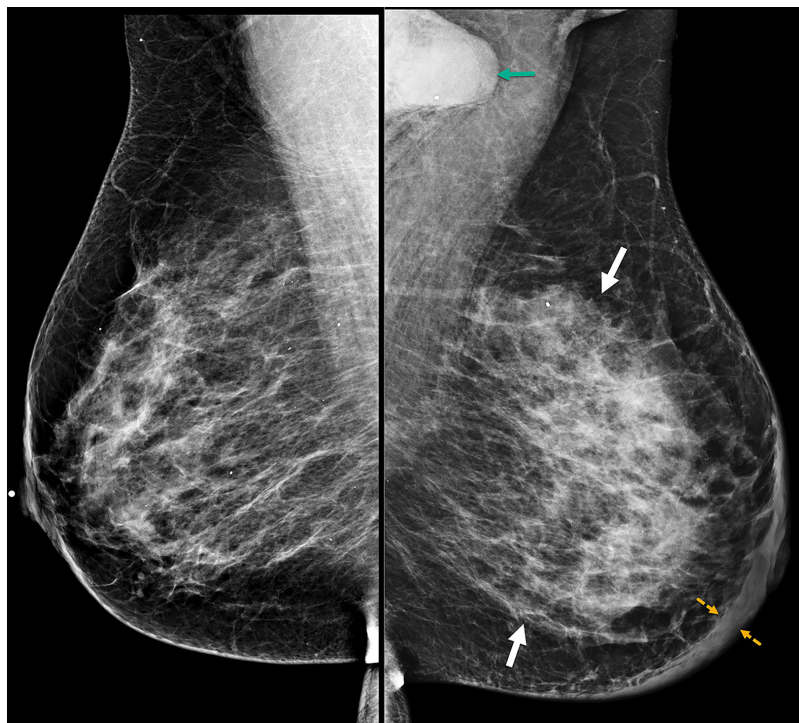

Figure 2. Mediolateral oblique left digital mammogram demonstrates diffuse skin thickening (solid yellow arrow) and suspicious, fine-linear pleomorphic calcifications (double-head dashed white arrow) spanning over 8.5 cm in the upper outer quadrant. BI-RADS Category 4C: suspicious for malignancy.



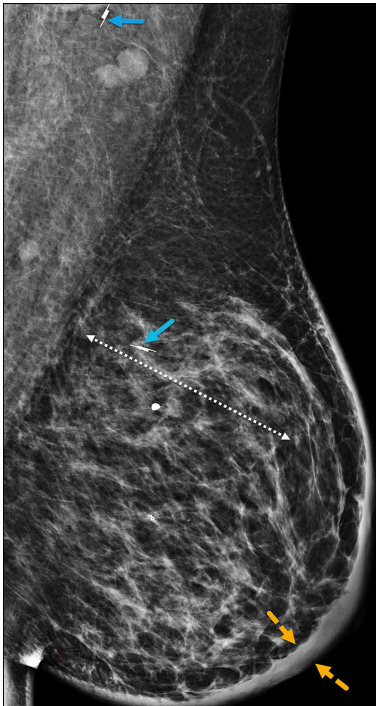

cases, no identifiable mass may be observed and/or the mammogram

Figure 3. An irregular mass identified on ultrasound with a biopsy of the same case as that in Figure 2 reveals invasive ductal carcinoma and ductal carcinoma in situ (blue solid arrow).



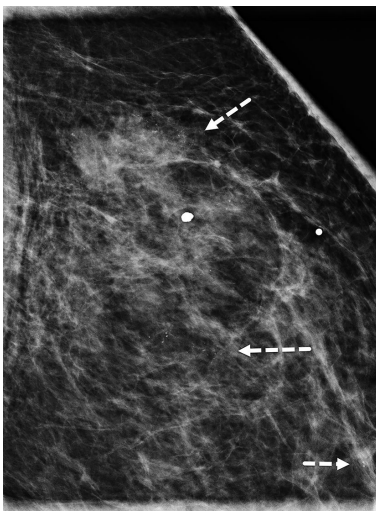

may be interpreted as normal.¹³ The features most associated with IBC include diffuse breast enlargement, trabecular thickening, global skin thickening, and ipsilateral axillary lymphadenopathy (Figure 1).¹⁴⁻¹⁶ Skin and trabecular thickening, although nonspecific, are subtle early findings observed in 80% of IBC cases.¹⁵⁻¹⁷ Less commonly seen mammographic findings include a visible irregular mass, architectural distortion, or calcifications (Figures 2, 3).^{14,17}

The ability of mammography to detect a primary breast lesion in patients with IBC is limited; one retrospective study found that only 20% of cases demonstrated a detectable primary lesion on mammography.¹⁵ 97% of subjects in the same study had nonfatty breasts, leading the authors to suggest that the dense breast parenchyma background likely contributed to the poor visibility of lesions (Figures 4, 5).¹⁵ Another study observed that findings of skin thickening, axillary adenopathy, trabecular thickening, and nipple-areolar swelling were significantly more frequent in IBC than in non-IBC cases, while the presence of a mass was more commonly associated with non-IBC cases.¹⁸ Compared with other imaging modalities, mammography is the least sensitive to multifocal and multicentric disease in patients with IBC.¹⁵

Ultrasound

Common sonographic features of IBC include one or more masses, skin thickening, tissue edema with lymphatic dilation, and regional lymphadenopathy.¹⁵⁻²⁰ However, these are nonspecific features that overlap with findings seen in benign conditions such as mastitis and in other malignancies such as locally advanced breast cancer (Figure 6). As a result, diagnosis with ultrasound alone can be challenging. If an index mass is

identified, its common sonographic morphology includes hypoechoic mass with lobulated or irregular margins and posterior acoustic shadowing.²¹⁻²³ Ultrasound does not reliably detect microcalcifications, for which mammography remains the most sensitive modality for identification. Architectural distortion and diffuse posterior acoustic shadowing (Figure 7), often multifocal and multicentric in distribution, are observed in over 80% of cases.^{15,16}

The inflammation seen in IBC is associated with increased vascularity of the breast lesions and surrounding parenchyma, which correlates with the erythema observed on physical examination. Diffuse skin thickening, a hallmark of IBC, can be quantified on ultrasound. Skin and breast edema are also commonly noted (Figure 7). The dermal emboli and dermal lymphatic involvement characteristic of IBC may account for sonographic findings of diffuse hypoechoic and thickened skin with an indistinct dermal-subcutaneous fat interface.^{20,24} Breast edema can extend into the chest wall and pleural spaces and may require multimodality imaging for complete evaluation.

MRI

MRI is superior to mammography and ultrasound in identifying index tumor masses (Figure 8), which are also referred to as primary breast parenchymal lesions (BPLs).^{15,19} In a study at our center, MRI successfully identified all BPLs, while ultrasound identified 95%, and mammography 80%, of lesions in patients with a clinical diagnosis of IBC.¹⁹ Owing to its high sensitivity, MRI is recommended early in the evaluation of patients with clinical suspicion for IBC, particularly when mammography and ultrasound fail to detect lesions.

Figure 4. Mediolateral oblique view shows dense breast parenchyma, which obscures underlying masses. BI-RADS Category 0: incomplete, requires additional imaging evaluation.



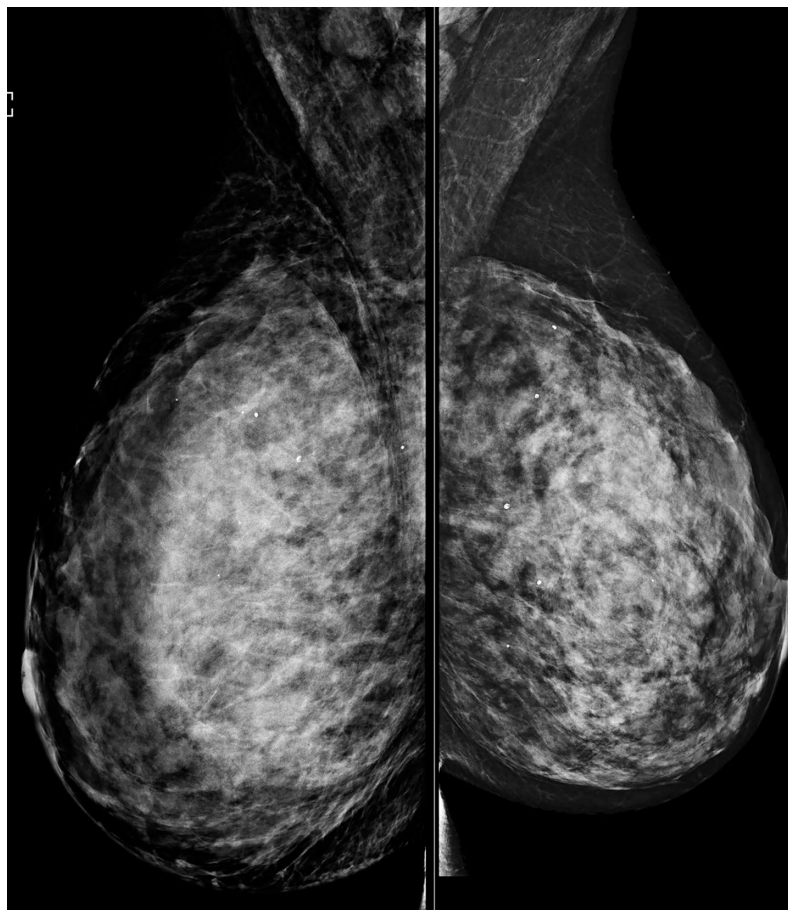

Additionally, MRI findings can guide biopsy procedures.

The multicentric distribution commonly associated with IBC, especially in dense enlarged and inflamed breasts (Figure 9), may best be appreciated on MRI. Edema of the subdermal breast, pre-pectoral region, and chest wall is more commonly seen in IBC than in other breast cancers and is most evident on T2 images (Figure 10).¹⁹ The presence of pre-pectoral edema has been suggested as a prognostic factor in breast cancer.^{25,26}

Diffuse skin thickening, observed in 90-100% of patients with IBC, may be present with or without skin enhancement or focal-enhancing skin lesions (Figure 11).¹⁹ Skin thickening typically involves the

entire breast and may extend across the midline or into the contralateral breast. Focal skin thickening adjacent to the BPL is more often associated with locally advanced or neglected carcinoma than with IBC.²⁷ Enhancing skin foci detected on MRI may represent tumor emboli or dermal lymphatic invasion, pathological hallmarks of IBC.

Nodal Staging

Bilateral nodal basins are visible on MRI despite artifact resulting from cardiac motion and respiration. The axillary level I and II nodal regions, as well as the internal mammary nodal basins, are often well visualized (Figure 12), while the supraclavicular and medial infraclavicular or axillary level III

regions are better evaluated with nodal ultrasound.

¹⁸F FDG PET/CT

PET/CT is recommended for patients with IBC at initial presentation, particularly when standard staging studies are inconclusive, and for identifying extra-axillary lymph node metastases (Figure 13) and occult distant disease.^{28,29} Since at least one-third of these patients present with distant metastases, the modality is also valuable for guiding treatment selection and determining prognosis.³⁰ PET/CT has demonstrated a sensitivity of 96-100% for PBL in IBC.^{31,32} However, false-positive findings are possible in such cases as mastitis, which may show FDG avidity similar to that of IBC.³²

PET/CT is particularly valuable for evaluating regional lymph node metastases in patients with IBC. Studies by Alberini, Groheux, and Caracki et al have highlighted its utility in identifying nodal disease in the axilla, as well as in the subpectoral, internal mammary, and supraclavicular lymph nodes.³¹⁻³⁴ In addition, PET/CT may identify metastatic disease not evident on clinical examination and/or other imaging modalities.

In addition to regional lymph node assessment, PET/CT is useful in identifying distant nodal disease (eg, mediastinal or contralateral axillary adenopathy) and distant metastases. Studies by Groheux et al and Carkaci et al reported that distant metastases were detected by the modality in 46% and 49% of patients with IBC, respectively.^{22,23} It was also superior to CT for distant lymph node, bone, and liver metastases, and it outperformed bone scans in identifying metastases in these tissues.²² However, chest CT was more sensitive for lung and pleural metastases.²² In certain

Figure 5. Axial postcontrast MRI of the same case as that in Figure 4 demonstrates multiple suspicious, enhancing masses (white arrows) throughout the dense right breast. Early phase dynamic MRI reveals tumoral enhancement from the delayed enhancement of background dense breast tissue. BI-RADS Category 5: highly suggestive of malignancy.

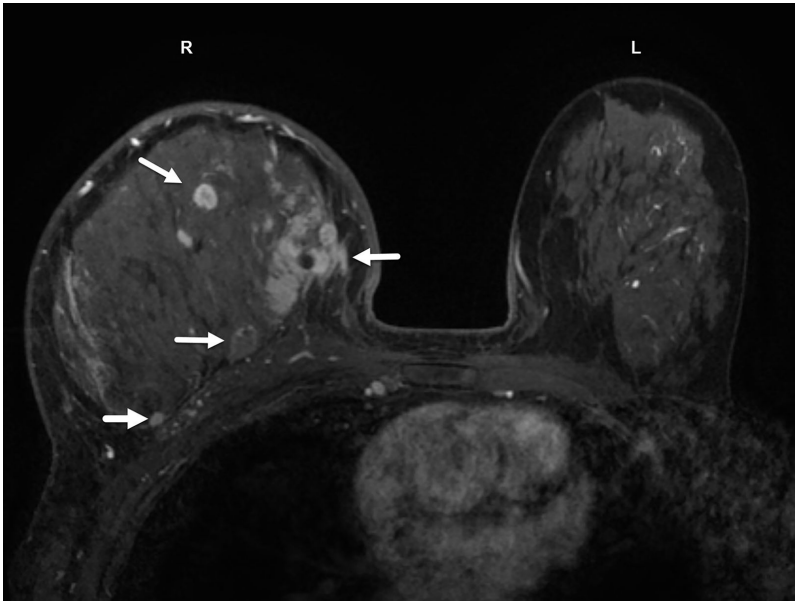

Figure 6. Sonogram of the left breast in a case of invasive ductal carcinoma shows a 4 cm mass with irregular margins and posterior acoustic shadowing (white arrows). BI-RADS Category 5: highly suggestive of malignancy. The skin is normal (yellow arrows), without thickening typically seen in inflammatory breast cancer.



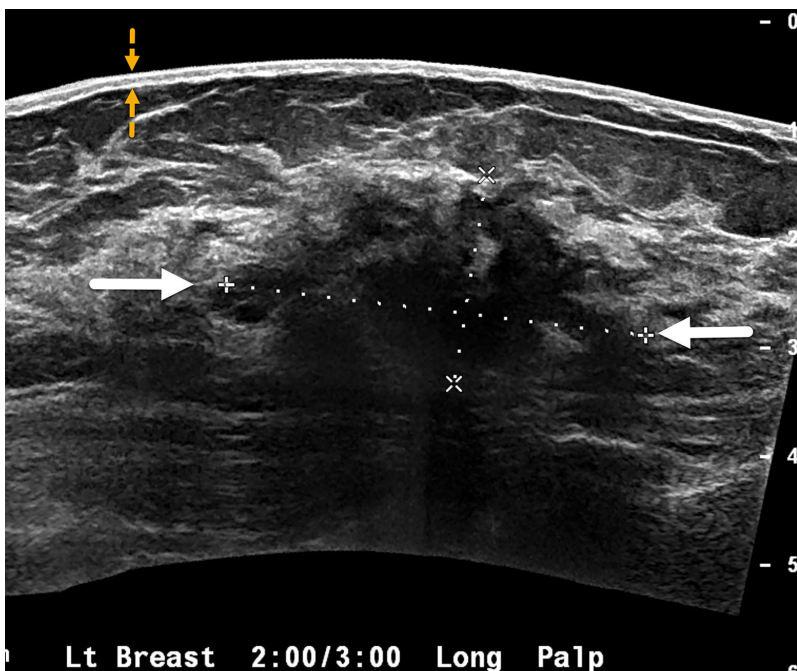

subsets of patients with IBC, such as those with triple-negative breast cancer, visceral metastases, or young age at diagnosis, up to 30%

of cases can present with brain metastasis. Therefore, brain MRI is recommended for these patients.³⁴

Treatment

Systemic Chemotherapy

IBC is highly aggressive, with poor survival rates. Before the introduction of systemic chemotherapy, fewer than 5% of patients treated with surgery and/or radiation therapy alone survived beyond 5 years, with a median survival under 15 months.^{35,36} Local recurrence rates were high, at approximately 50%, and many patients were candidates for surgery.³⁷ Over the past 2 decades, the consensus treatment for IBC has evolved to include systemic chemotherapy (with trastuzumab and endocrine therapy when indicated), followed by surgery and radiation therapy. Although IBC has been excluded from most prospective chemotherapy trials, retrospective trials have demonstrated the efficacy of systemic chemotherapy in IBC.

Anthracycline-based chemotherapy, introduced in the 1970s, significantly improved outcomes for IBC, achieving clinical response rates up to 72% and increasing 5- and 10-year survival rates compared with earlier treatments.³⁸⁻⁴⁴ Combining anthracycline-based chemotherapy with taxanes has further enhanced these responses. Studies at the MD Anderson Cancer Center that added paclitaxel to standard regimens increased pathological complete response (pCR) rates.³⁹⁻⁴³ Achieving pCR, particularly in the axillary lymph nodes, remains the most significant prognostic factor for long-term survival.⁴⁴

Approximately 17-30% of IBC cases are triple-negative; that is, the tumor lacks estrogen and progesterone receptors and HER2 overexpression.^{45,46} For these patients, adding pembrolizumab to neoadjuvant anthracycline-

Figure 7. Wide FOV sonogram of the right breast in a case of newly diagnosed inflammatory breast cancer demonstrates ill-defined hypoechoic architectural distortion (solid white arrows) with diffuse posterior acoustic shadowing measuring 12 cm (dotted line). Unlike the case in Figure 6, diffuse tumoral infiltration of the entire right breast and skin thickening—but no discrete breast masses—were detected. The thickened skin contains tiny hypoechoic lesions (yellow dotted arrows) suggestive of dermal lymphatic involvement. BI-RADS Category 4C: high suspicion for malignancy.

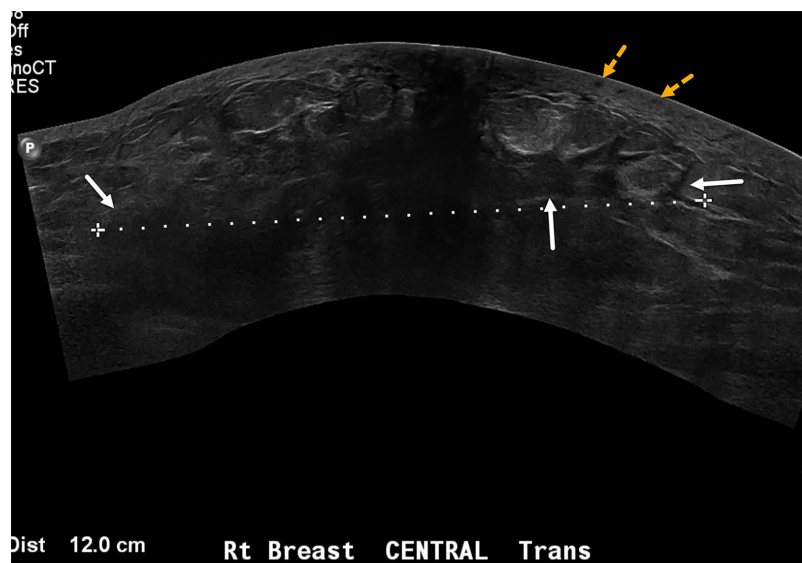

Figure 8. (A, B) Digital, mediolateral oblique mammogram in a senior patient with inflammatory breast cancer shows dense breast with no discrete mass. BI-RADS Category 0: needs additional imaging evaluation. Sagittal MR image of the same patient demonstrates multiple enhancing masses (solid white arrows) with irregular margins in multicentric distribution. Enhancing tumoral masses also extend into the anterior thickened skin (small yellow arrows) and infiltrate the chest wall (dotted blue arrows). BI-RADS Category 5: highly suggestive of malignancy.



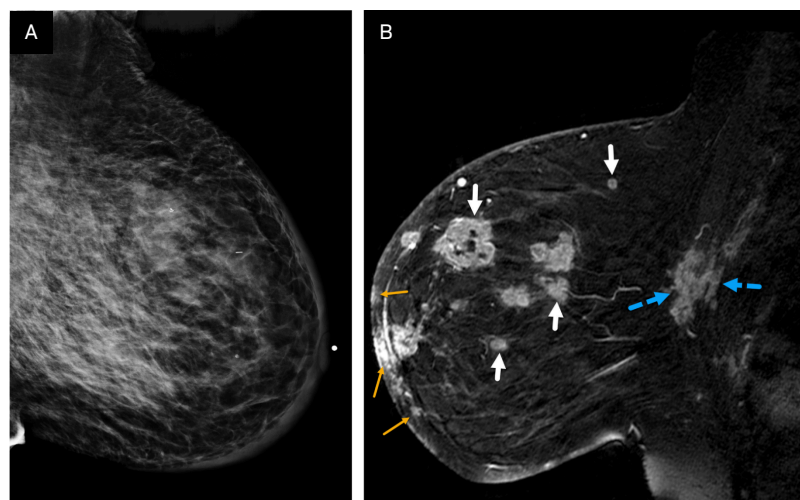

and taxane-based systemic chemotherapy has demonstrated improved pCR rates.⁴⁷ This combination is now widely used for triple-negative IBC.

HER2-positive IBC accounts for 36-60% of cases and

benefits significantly from trastuzumab-based regimens.^{48,49} The NOAH trial demonstrated that adding trastuzumab to standard chemotherapy significantly increased the pCR rate in patients with HER2-positive IBC.⁵⁰

Other studies corroborate these findings, suggesting that trastuzumab is essential to treatment in these cases.^{51,52}

No standard IBC-specific treatments currently exist for patients with advanced or metastatic disease. This highlights the importance of clinical trials, including those focusing on exploratory or novel targeted therapies for patients with advanced or metastatic IBC.

Surgery

Total mastectomy with axillary lymph node dissection (modified radical mastectomy) is recommended for patients with IBC. The optimal timing for surgery is 3-6 weeks after the completion of neoadjuvant systemic therapy. The primary goal is to excise all macroscopic diseases and obtain pathologically clear margins. Excising grossly abnormal skin is also recommended; in patients where primary closure is not possible, advanced wound coverage techniques, such as skin grafting or myocutaneous flap closure with assistance from plastic surgery, may be indicated. Because breast skin excision is necessary for patients with IBC, immediate reconstruction is contraindicated. An MD Anderson Cancer Center study evaluating long-term outcomes in patients who completed trimodal therapy (neoadjuvant systemic therapy, modified radical mastectomy, and radiation) showed durable survival and a local recurrence rate of 6.9%, which is comparable to that of non-IBC patients.⁵² Metastatic spread to the regional nodes is noted at presentation in most patients; axillary dissection is recommended in these cases. De-escalation measures such as breast conservation and limited axillary surgeries, which have not been well studied in patients

Figure 9. (A, B) Digital left craniocaudal mammogram demonstrates a mass in the lateral breast with irregular margins (solid white arrows) and mild medial skin thickening. BI-RADS Category 4C: high suspicion for malignancy. Axial postcontrast MRI of the same patient reveals additional tumoral lesions distributed multicentrically throughout the rest of the breast (small yellow arrows), along with the mass seen on mammogram (solid white arrow). Diffuse skin thickening is also observed of the left breast. BI-RADS Category 5: highly suggestive of malignancy. The multicentric disease is more conspicuous on the MRI than on the mammogram.

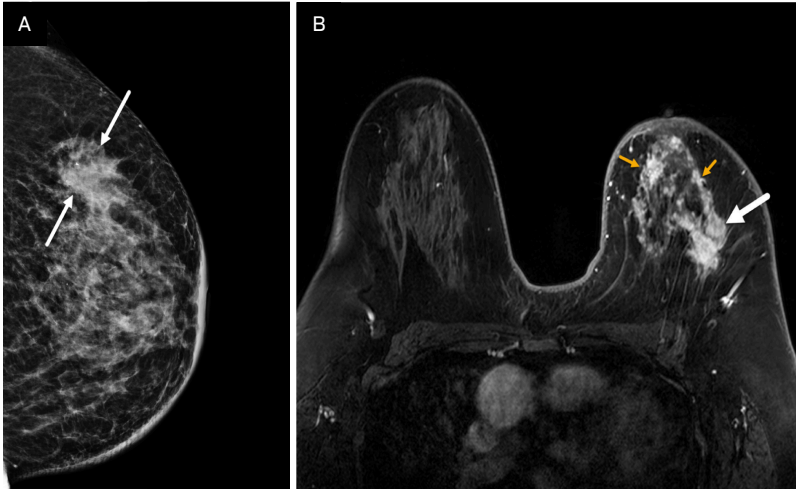

Figure 10. Noncontrast axial T2 MRI of both breasts in a patient with inflammatory breast cancer who presented with a 1-month history of rapid left breast swelling and redness that did not improve with antibiotic therapy. MRI demonstrates edema (bright T2 signals) in the thickened skin (yellow arrows), in the tumoral masses (white arrow), and in the chest wall and subpectoral region (blue arrow). Edema also crosses the midline into the contralateral chest wall (dotted yellow arrow). BI-RADS Category 5: highly suggestive of malignancy.

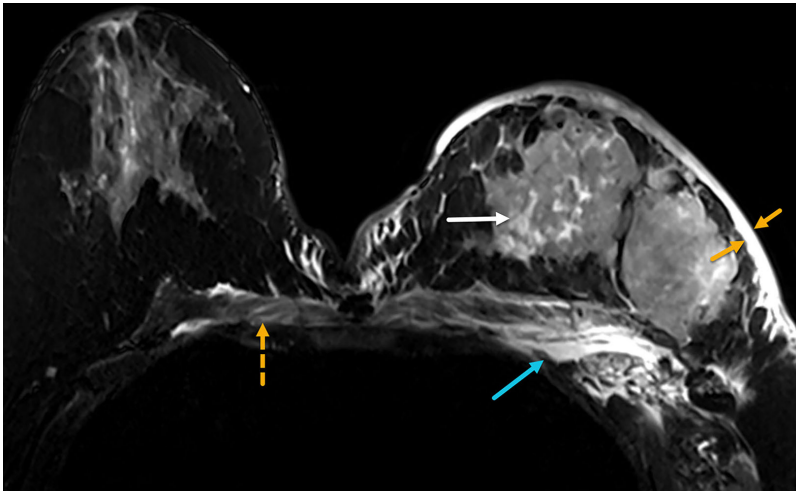

with IBC, may be associated with increased rates of local recurrence.⁵³ As such, total mastectomy with axillary dissection remains the recommended approach to these cases.

Radiation Therapy

All patients should be offered radiation therapy regardless of treatment response. Radiation targets the chest wall and undissected draining lymphatics,

Figure 11. Sagittal postcontrast MRI of the left breast in a patient with inflammatory breast cancer who initially presented with mastitis-like symptoms not resolved with antibiotics. MRI demonstrates global skin thickening with multiple skin lesions in the dermis of the inferior breast (dotted yellow arrows). Conglomerate of suspicious breast masses are seen in all quadrants (solid white arrows). BI-RADS Category 5: highly suggestive of malignancy.



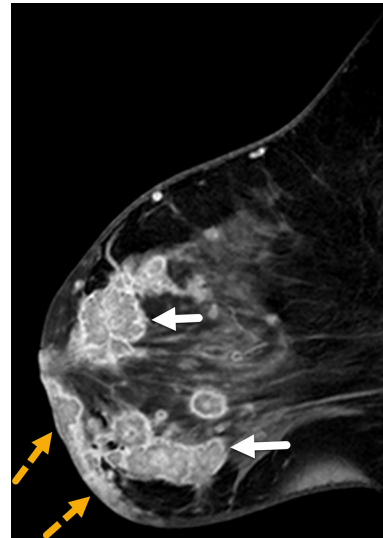

with an extra dose (boost) to the chest wall and any undissected clinical stage N3 disease (infraclavicular, supraclavicular, or internal mammary lymph nodes). Dose fractionation details can be found online.⁵⁴ While historical locoregional control rates are low, at approximately 80% over 5 years, recent data show significant improvement with a risk-stratified approach.⁵⁴ It is important to note that patients with IBC were excluded in recently presented clinical trials of de-escalation treatment, including hypofractionation and observation after pCR. Therefore, these approaches should be avoided in these patients.

Figure 12. (A) Axial postcontrast MR image in a patient with inflammatory breast cancer (IBC) shows suspicious left axillary level I and III lymph nodes (solid yellow arrows). Biopsy confirmed metastatic adenopathy. Pma, pectoralis major muscle; Pmi, pectoralis minor muscle. (B) Axial postcontrast MRI in another patient with IBC shows suspicious right internal mammary node (yellow arrow) next to the internal thoracic vein (blue arrow). Biopsy of the internal mammary Internal thoracic artery (red arrow).

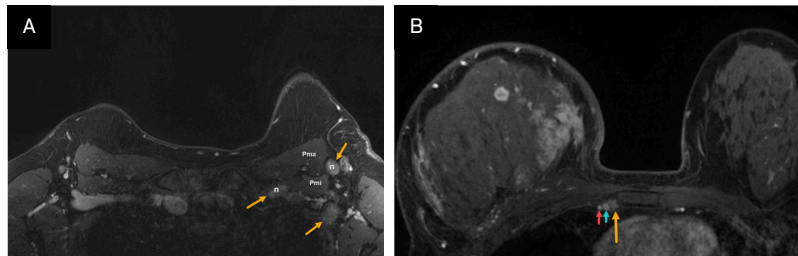

Figure 13. Two axial images of the ^{18}F -FDG-PET/CT exam in a patient with inflammatory breast cancer reveal right axillary level I, II, and III hypermetabolic nodes (yellow arrow) and contralateral superior mediastinal nodes (green arrow). The patient has multiple hypermetabolic right breast tumoral masses (white arrow) within the enlarged inflamed right breast.



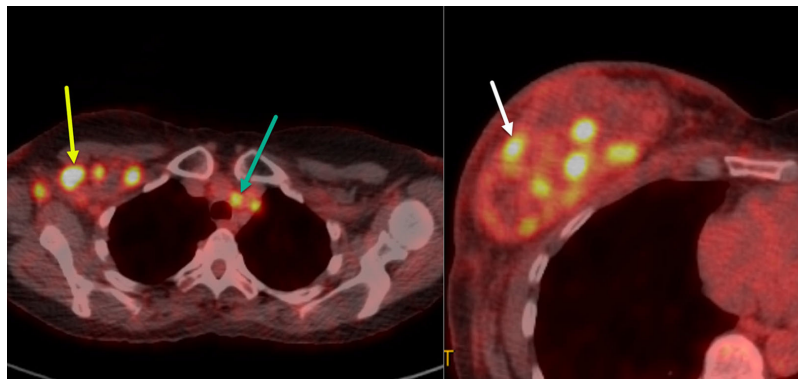

Conclusion

IBC is a rare and aggressive form of advanced breast cancer characterized by rapid progression and distinct skin findings. Accurate, timely diagnosis is essential as skin findings overlap with benign pathologies such as infection and mastitis. Standard-of-care confirmatory imaging tests consist of mammography, breast and nodal ultrasound, and MRI. PET/CT is instrumental in detecting distant metastases and disease staging. Standard-of-care treatment involves a multimodal approach with chemotherapy, mastectomy with axillary lymph node dissection, and radiation therapy. Despite advances in imaging technology and emerging chemotherapies, IBC survival rates

remain poor, underscoring the importance of continued research and encouraging participation in clinical trials.

References

- 1) Abraham HG, Xia Y, Mukherjee B, Merajver SD. Incidence and survival of inflammatory breast cancer between 1973 and 2015 in the SEER database. *Breast Cancer Res Treat.* 2021;185(1):229-238. doi:10.1007/s10549-020-05938-2
- 2) Hance KW, Anderson WF, Devesa SS, Young HA, Levine PH. Trends in inflammatory breast carcinoma incidence and survival: the surveillance, epidemiology, and end results program at the National Cancer Institute. *J Natl Cancer Inst.* 2005;97(13):966-975. doi:10.1093/jnci/dji172
- 3) Menta A, Fouad TM, Lucci A, et al. Inflammatory breast cancer: what to know about this unique, aggressive breast cancer. *Surg Clin North Am.* 2018;98(4):787-800. doi:10.1016/j.suc.2018.03.009

- 4) Dawood S, Merajver SD, Viens P, et al. International expert panel on inflammatory breast cancer: consensus statement for standardized diagnosis and treatment. *Ann Oncol.* 2011;22(3):515-523. doi:10.1093/annonc/mdq345
- 5) Lê MG, Arriagada R, Contesso G, et al. Dermal lymphatic emboli in inflammatory and noninflammatory breast cancer: a French-Tunisian joint study in 337 patients. *Clin Breast Cancer.* 2005;6(5):439-445. doi:10.3816/CBC.2005.n.049
- 6) Amin MB, Edge SB, Greene FL, et al. *AJCC Cancer Staging Manual.* 8th ed. Springer; 2017.
- 7) Schairer C, Hablas A, Eldein IAS, et al. Clinico-pathologic and mammographic characteristics of inflammatory and non-inflammatory breast cancer at six centers in North Africa. *Breast Cancer Res Treat.* 2019;176(2):407-417. doi:10.1007/s10549-019-05237-5
- 8) Edge S, Byrd D, C C, eds. *AJCC Cancer Staging Manual.* 7th ed. Springer. 2010:345-376.
- 9) Lynce F, Niman SM, Kai M, et al. Development of a multi-institutional dataset to validate a novel inflammatory breast cancer diagnostic score. *J Natl Cancer Inst.* 2025. doi:10.1093/jnci/djaf088
- 10) United States Cancer Statistics. *KFF Analysis of United States Cancer Statistics - Incidence: 1999 - 2017, WONDER Online Database.* United States Department of Health and Human Services. Centers for Disease Control and Prevention and National Cancer Institute; 2020. <https://wonder.cdc.gov/cancer.html>
- 11) Dabi Y, Darrigues L, Pons K, et al. Incidence of inflammatory breast cancer in patients with clinical inflammatory breast symptoms. *PLoS One.* 2017;12(12):e0189385. doi:10.1371/journal.pone.0189385
- 12) Froman J, Landercasper J, Ellis R, De Maiffe B, Theede L. Red breast as a presenting complaint at a breast center: an institutional review. *Surgery.* 2011;149(6):813-819. doi:10.1016/j.surg.2010.12.013
- 13) Kamal RM, Hamed ST, Salem DS. Classification of inflammatory breast disorders and step by step diagnosis. *Breast J.* 2009;15(4):367-380. doi:10.1111/j.1524-4741.2009.00740.x
- 14) Yeh ED, Jacene HA, Bellon JR, et al. What radiologists need to know about diagnosis and treatment of inflammatory breast cancer: a multidisciplinary approach. *Radiographics.* 2013;33(7):2003-2017. doi:10.1148/rg.337135503

- 15) Yang WT, Le-Petross HT, Macapinlac H, et al. Inflammatory breast cancer: PET/CT, MRI, mammography, and sonography findings. *Breast Cancer Res Treat.* 2008;109(3):417-426. doi:10.1007/s10549-007-9671-z
- 16) Günhan-Bilgen I, Ustün EE, Memiş A. Inflammatory breast carcinoma: mammo-graphic, ultrasonographic, clinical, and pathologic findings in 142 cases. *Radiol-ogy.* 2002;223(3):829-838. doi:10.1148/radiol.2233010198
- 17) Yamauchi H, Woodward WA, Valero V, et al. Inflammatory breast cancer: what we know and what we need to learn. *Oncologist.* 2012;17(7):891-899. doi:10.1634/theoncologist.2012-0039
- 18) Le-Petross HT, Cristofanilli M, Carkaci S, et al. MRI features of inflammatory breast cancer. *AJR Am J Roentgenol.* 2011;197(4):W769-W776. doi:10.2214/AJR.10.6157
- 19) Chow CK. Imaging in inflammatory breast carcinoma. *Breast Dis.* 2005;22:45-54. doi:10.3233/bd-2006-22106
- 20) Wright FC, Zubovits J, Gardner S, et al. Optimal assessment of residual disease after neo-adjuvant therapy for locally advanced and inflammatory breast cancer—clinical examination, mammography, or magnetic resonance imaging? *J Surg Oncol.* 2010;101(7):604-610. doi:10.1002/jso.21559
- 21) Groheux D, Giacchetti S, Delord M, et al. 18F-FDG PET/CT in staging patients with locally advanced or inflammatory breast cancer: comparison to conventional staging. *J Nucl Med.* 2013;54(1):5-11. doi:10.2967/jnumed.112.106864
- 22) Carkaci S, Macapinlac HA, Cristofanilli M, et al. Retrospective study of 18F-FDG PET/CT in the diagnosis of inflammatory breast cancer: preliminary data. *J Nucl Med.* 2009;50(2):231-238. doi:10.2967/jnumed.108.056010
- 23) Bonnier P, Charpin C, Lejeune C, et al. Inflammatory carcinomas of the breast: a clinical, pathological, or a clinical and pathological definition? *Int J Cancer.* 1995;62(4):382-385. doi:10.1002/ijc.2910620404
- 24) Harada TL, Uematsu T, Nakashima K, et al. Evaluation of breast edema findings at T2-weighted breast MRI is useful for diagnosing occult inflammatory breast cancer and can predict prognosis after neoadjuvant chemotherapy. *Radiology.* 2021;299(1):53-62. doi:10.1148/radiol.2021202604
- 25) Uematsu T, Kasami M, Watanabe J. Is evaluation of the presence of prepectoral edema on T2-weighted with fat-suppression 3T breast MRI a simple and readily available noninvasive technique for estimation of prognosis in patients with breast cancer? *Breast Cancer.* 2014;21(6):684-692. doi:10.1007/s12282-013-0440-z
- 26) Hirko KA, Soliman AS, Banerjee M, et al. A comparison of criteria to identify inflammatory breast cancer cases from medical records and the surveillance, epidemiology and end results data base, 2007–2009. *Breast J.* 2014;20(2):185-191. doi:10.1111/tbj.12234
- 27) Bertagna F, Treglia G, Orlando E, et al. Prevalence and clinical significance of incidental F18-FDG breast uptake: a systematic review and meta-analysis. *Jpn J Radiol.* 2014;32(2):59-68. doi:10.1007/s11604-013-0270-0
- 28) Gradishar WJ, Moran MS, Abraham J, et al. Breast cancer, version 3.2022, NCCN clinical practice guidelines in oncology. *J Natl Compr Canc Netw.* 2022;20(6):691-722. doi:10.6004/jnccn.2022.0030
- 29) Fouad TM, Kogawa T, Liu DD, et al. Erratum to: overall survival differences between patients with inflammatory and noninflammatory breast cancer presenting with distant metastasis at diagnosis. *Breast Cancer Res Treat.* 2015;152(2):417. doi:10.1007/s10549-015-3477-1
- 30) Patel MM, Le-Petross HT. Baseline FDG PET-CT imaging is necessary for newly diagnosed inflammatory breast cancer patients: a narrative review. *Chin Clin Oncol.* 2021;10(6):56. doi:10.21037/cco-21-82
- 31) Alberini JL, Lerebours F, Wartski M, et al. 18F-fluorodeoxyglucose positron emission tomography/computed tomography (FDG-PET/CT) imaging in the staging and prognosis of inflammatory breast cancer. *Cancer.* 2009;115(21):5038-5047. doi:10.1002/cncr.24534
- 32) Warren LEG, Niman SM, Remolano MC, et al. Incidence, characteristics, and management of central nervous system metastases in patients with inflammatory breast cancer. *Cancer.* 2022;128(23):4085-4094. doi:10.1002/cncr.34441
- 33) Han S, Choi JY. Impact of 18F-FDG PET, PET/CT, and PET/MRI on staging and management as an initial staging modality in breast cancer: a systematic review and meta-analysis. *Clin Nucl Med.* 2021;46(4):271-282. doi:10.1097/RLU.00000000000003502
- 34) Bozzetti F, Saccozzi R, De Lena M, Salvadori B. Inflammatory cancer of the breast: analysis of 114 cases. *J Surg Oncol.* 1981;18(4):355-361. doi:10.1002/sjo.2930180405
- 35) Zucali R, Uslenghi C, Kenda R, Bonadonna G. Natural history and survival of inoperable breast cancer treated with radiotherapy and radiotherapy followed by radical mastectomy. *Cancer.* 1976;37(3):1422-1431. doi:10.1002/1097-0142(197603)37:3<1422::aid-cnrc2820370325>3.0.co;2-y
- 36) Macdonald SM, Harris EER, Arthur DW, et al. ACR appropriateness criteria® locally advanced breast cancer. *Breast J.* 2011;17(6):579-585. doi:10.1111/j.1524-4741.2011.01150.x
- 37) Thoms WW Jr, McNeese MD, Fletcher GH, et al. Multimodal treatment for inflammatory breast cancer. *Int J Radiat Oncol Biol Phys.* 1989;17(4):739-745. doi:10.1016/0360-3016(89)90060-6
- 38) Ueno NT, Buzdar AU, Singletary SE, et al. Combined-modality treatment of inflammatory breast carcinoma: twenty years of experience at M. D. Anderson Cancer Center. *Cancer Chemother Pharmacol.* 1997;40(4):321-329. doi:10.1007/s002800050664
- 39) Blumenschein G, Montague ED, Eckles NE, et al. Sequential combined modality therapy for inflammatory breast cancer. *Breast.* 1976;2:16-20.
- 40) Koh EH, Buzdar AU, Ames FC, et al. Inflammatory carcinoma of the breast: results of a combined-modality approach—M. D. Anderson Cancer Center experience. *Cancer Chemother Pharmacol.* 1990;27(2):94-100. doi:10.1007/BF00689090
- 41) Singletary SE, Ames FC, Buzdar AU. Management of inflammatory breast cancer. *World J Surg.* 1994;18(1):87-92. doi:10.1007/BF00348197
- 42) Buzdar AU, Singletary SE, Booser DJ, et al. Combined modality treatment of stage III and inflammatory breast cancer. *Surg Oncol Clin N Am.* 1995;4(4):715-734. doi:10.1016/S1055-3207(18)30426-5
- 43) Baldini E, Gardin G, Evagelista G, et al. Long-term results of combined-modality therapy for inflammatory breast carcinoma. *Clin Breast Cancer.* 2004;5(5):358-363. doi:10.3816/cbc.2004.n.042
- 44) Li J, Gonzalez-Angulo AM, Allen PK, et al. Triple-negative subtype predicts poor overall survival and high locoregional relapse in inflammatory breast cancer. *Oncologist.* 2011;16(12):1675-1683. doi:10.1634/theoncologist.2011-0196
- 45) Bertucci F, Finetti P, Rougemont J, et al. Gene expression profiling identifies molecular subtypes of inflammatory breast cancer. *Cancer Res.* 2005;65(6):2170-2178. doi:10.1158/0008-5472.CAN-04-4115
- 46) Schmid P, Cortes J, Pusztai L, et al. Pembrolizumab for early triple-negative breast cancer. *N Engl J Med.* 2020;382(9):810-821. doi:10.1056/NEJMoa1910549

- 47) Guérin M, Sheng ZM, Andrieu N, Riou G. Strong association between c-myc and oestrogen-receptor expression in human breast cancer. *Oncogene*. 1990;5(1):131-135.
- 48) Parton M, Dowsett M, Ashley S, et al. High incidence of HER-2 positivity in inflammatory breast cancer. *Breast*. 2004;13(2):97-103. doi:10.1016/j.breast.2003.08.004
- 49) Gianni L, Eiermann W, Semiglazov V, et al. Neoadjuvant chemotherapy with trastuzumab followed by adjuvant trastuzumab versus neoadjuvant chemotherapy alone, in patients with HER2-positive locally advanced breast cancer (the NOAH trial): a randomised controlled superiority trial with a parallel HER2-negative cohort. *Lancet*. 2010;375(9712):377-384. doi:10.1016/S0140-6736(09)61964-4
- 50) Hurley J, Doliny P, Reis I, et al. Docetaxel, cisplatin, and trastuzumab as primary systemic therapy for human epidermal growth factor receptor 2-positive locally advanced breast cancer. *J Clin Oncol*. 2006;24(12):1831-1838. doi:10.1200/JCO.2005.02.8886
- 51) Van Pelt AE, Mohsin S, Elledge RM, et al. Neoadjuvant trastuzumab and docetaxel in breast cancer: preliminary results. *Clin Breast Cancer*. 2003;4(5):348-353. doi:10.3816/cbc.2003.n.040
- 52) Adesoye T, Everidge S, Chen J, et al. Low rates of local-regional recurrence among inflammatory breast cancer patients after contemporary trimodal therapy. *Ann Surg Oncol*. 2023;30(10):6232-6240. doi:10.1245/s10434-023-13906-5
- 53) Layman R, LucciA, Woodward WA, et al. Breast Cancer—Inflammatory (IBC); 2023. Accessed January 14, 2025. <https://www.mdanderson.org/content/dam/mdanderson/documents/for-physicians/algorithms/cancer-treatment/ca-%20treatment-breast-inflammatory-web-algorithm.pdf>
- 54) Rosso KJ, Tadros AB, Weiss A, et al. Improved locoregional control in a contemporary cohort of non-metastatic inflammatory breast cancer patients undergoing surgery. *Ann Surg Oncol*. 2017;24(10):2981-2988. doi:10.1245/s10434-017-5952-x